

Orthopedic Foundation for Animals
Elbow Dysplasia Evaluation Report



A Not-for-Profit
Organization

DREAMWORKS REASON TO BELIEVE
registered name

P898211
registration no.

WHITE SHEPHERD
breed

M
sex

film/test/lab #

02/11/2018
date of birth

276099200000323
tattoo/microchip/DNA profile

46
age at evaluation in months

2348735
application number

WHS-EL163M46-U-VPI
O.F.A. NUMBER

04/21/2022
date of report

This number issued with the right to correct or
revoke by the Orthopedic Foundation for Animals.

Veterinarian

HEELIX
GROUWESTEENSTRAAT 50
9170 SINT-PAUWELS OVL
BELGIUM

Owner

ARNO CERPENTIER
G VANDENHEUVELSTRAAT 92
2230 RAMSEL BG
BELGIUM

RADIOGRAPHIC EVALUATION OF PHENOTYPE WITH RESPECT TO ELBOW DYSPLASIA

ELBOW JOINTS -- FLEXED LATERAL VIEW

 ✓ negative for elbow dysplasia L ✓ R ✓

ELBOW DYSPLASIA

GRADE I L _____ R _____
GRADE II L _____ R _____
GRADE III L _____ R _____

RADIOGRAPHIC FINDINGS

degenerative joint disease (DJD) L _____ R _____
united anconeal process (UAP) L _____ R _____
fragmented coronoid process (FCP) L _____ R _____
osteochondrosis L _____ R _____

G.G. Keller, DVM

G.G. KELLER, DVM, MS, DACVR
CHIEF OF VETERINARY SERVICES

Orthopedic Foundation for Animals
Hip Dysplasia Evaluation Report



A Not-for-Profit
Organization

DREAMWORKS REASON TO BELIEVE
registered name

P898211
registration no.

WHITE SHEPHERD
breed

M
sex

film/test/lab #

02/11/2018
date of birth

276099200000323
tattoo/microchip/DNA profile

46
age at evaluation in months

2348735
application number

WHS-183G46M-U-VPI
O.F.A. NUMBER

04/21/2022
date of report

This number issued with the right to correct or
revoke by the Orthopedic Foundation for Animals.

Veterinarian

HEELIX
GROUWESTEENSTRAAT 50
9170 SINT-PAUWELS OVL
BELGIUM

Owner

ARNO CERPENTIER
G VANDENHEUVELSTRAAT 92
2230 RAMSEL BG
BELGIUM

RADIOGRAPHIC EVALUATION OF PELVIC PHENOTYPE WITH RESPECT TO HIP DYSPLASIA

_____ **EXCELLENT HIP JOINT CONFORMATION**

superior hip joint conformation as compared with
other individuals of the same breed and age

_____ **BORDERLINE HIP JOINT CONFORMATION**

marginal hip joint conformation of indeterminate
status with respect to hip dysplasia at this time --
Repeat study in six months

✓

_____ **GOOD HIP JOINT CONFORMATION**

well formed hip joint conformation as compared
with other individuals of the same breed and age

_____ **MILD HIP DYSPLASIA**

radiographic evidence of minor dysplastic
changes of the hip joints

_____ **FAIR HIP JOINT CONFORMATION**

minor irregularities of the hip joint conformation as
compared with other individuals of the same
breed and age

_____ **MODERATE HIP DYSPLASIA**

well defined radiographic evidence of dysplastic
changes of the hip joints

_____ **SEVERE HIP DYSPLASIA**

radiographic evidence of marked dysplastic
changes of the hip joints

RADIOGRAPHIC FINDINGS

- _____ subluxation
_____ remodeling of femoral head/neck
_____ osteoarthritis/degenerative joint disease
_____ shallow acetabula
_____ acetabular rim/edge change

- _____ unilateral pathology _____ left _____ right
_____ transitional vertebra
_____ spondylosis
_____ panosteitis

G.G. KELLER, DVM, MS, DACVR
CHIEF OF VETERINARY SERVICES

Tabel 1

Name	Reg #	Sex	Breed	Birth Date	Exam Date	Submission	Film/Test#	Results	Owner
DREAMWORKS REASON TO BELIEVE	P898211	M	WHITE SHEPHERD	02/11/2018	12/30/2021	ELBOW		NORMAL	ARNO CERPENTIER
DREAMWORKS REASON TO BELIEVE	P898211	M	WHITE SHEPHERD	02/11/2018	12/30/2021	HIPS		GOOD	ARNO CERPENTIER

Dreamworks Reason To Believe

chip 276099200000323

P898-211

30/12/2021



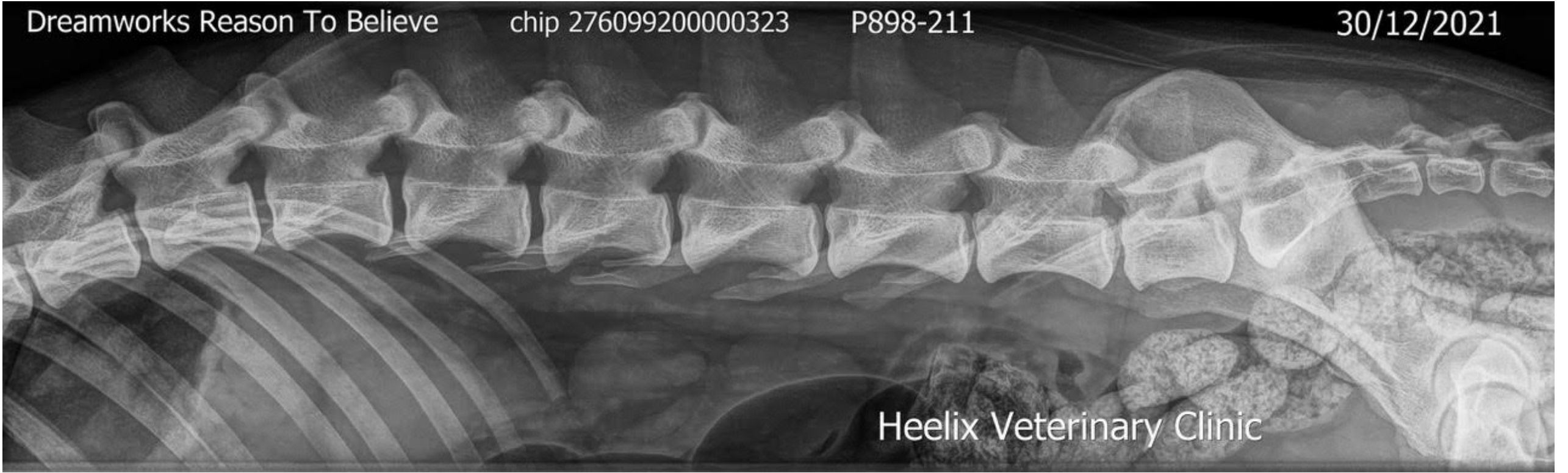

Heelix Veterinary Clinic

Dreamworks Reason To Believe

chip 276099200000323

P898-211

30/12/2021



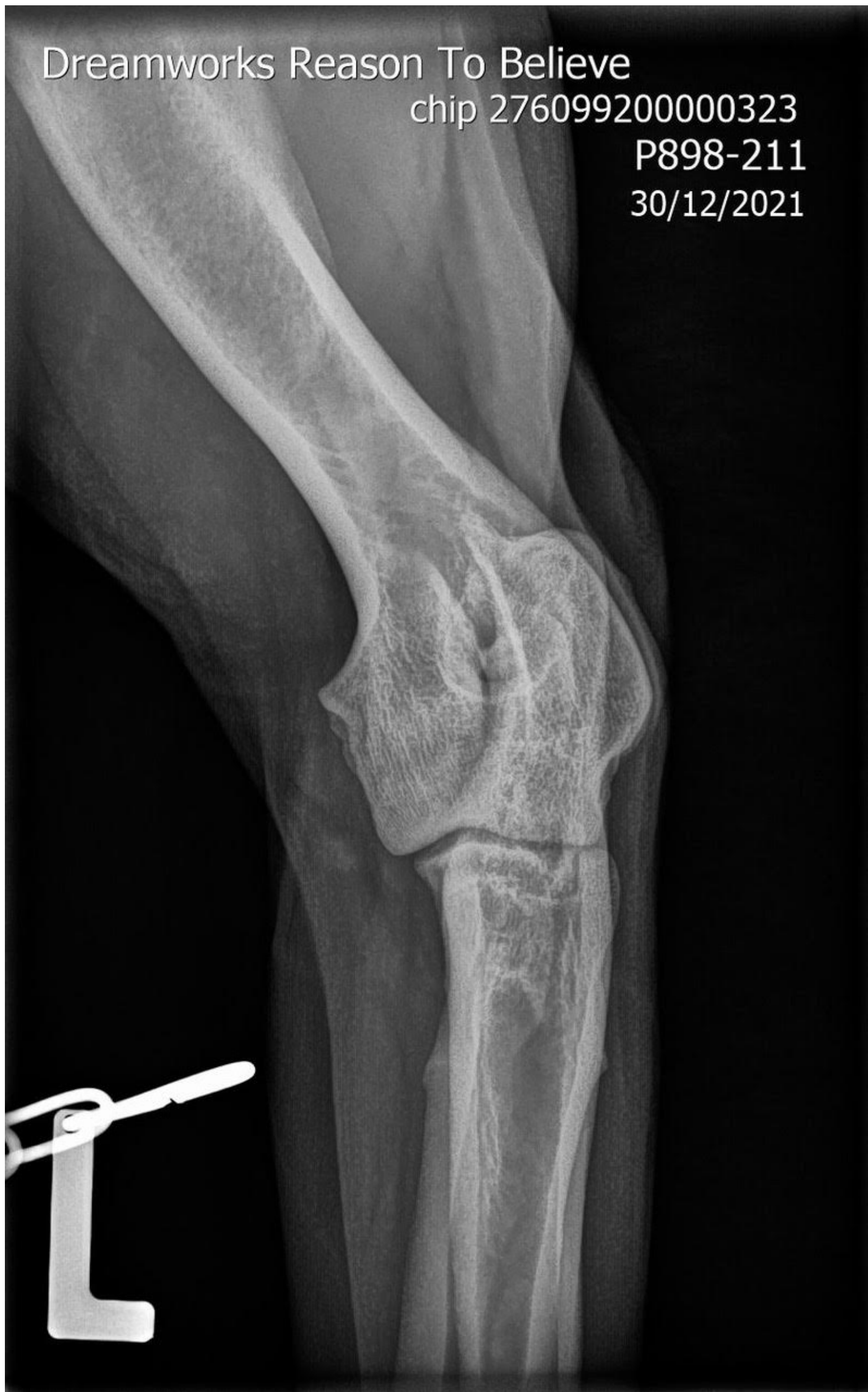

Dreamworks Reason To Believe

chip 276099200000323

P898-211

30/12/2021

Heelix Veterinary Clinic



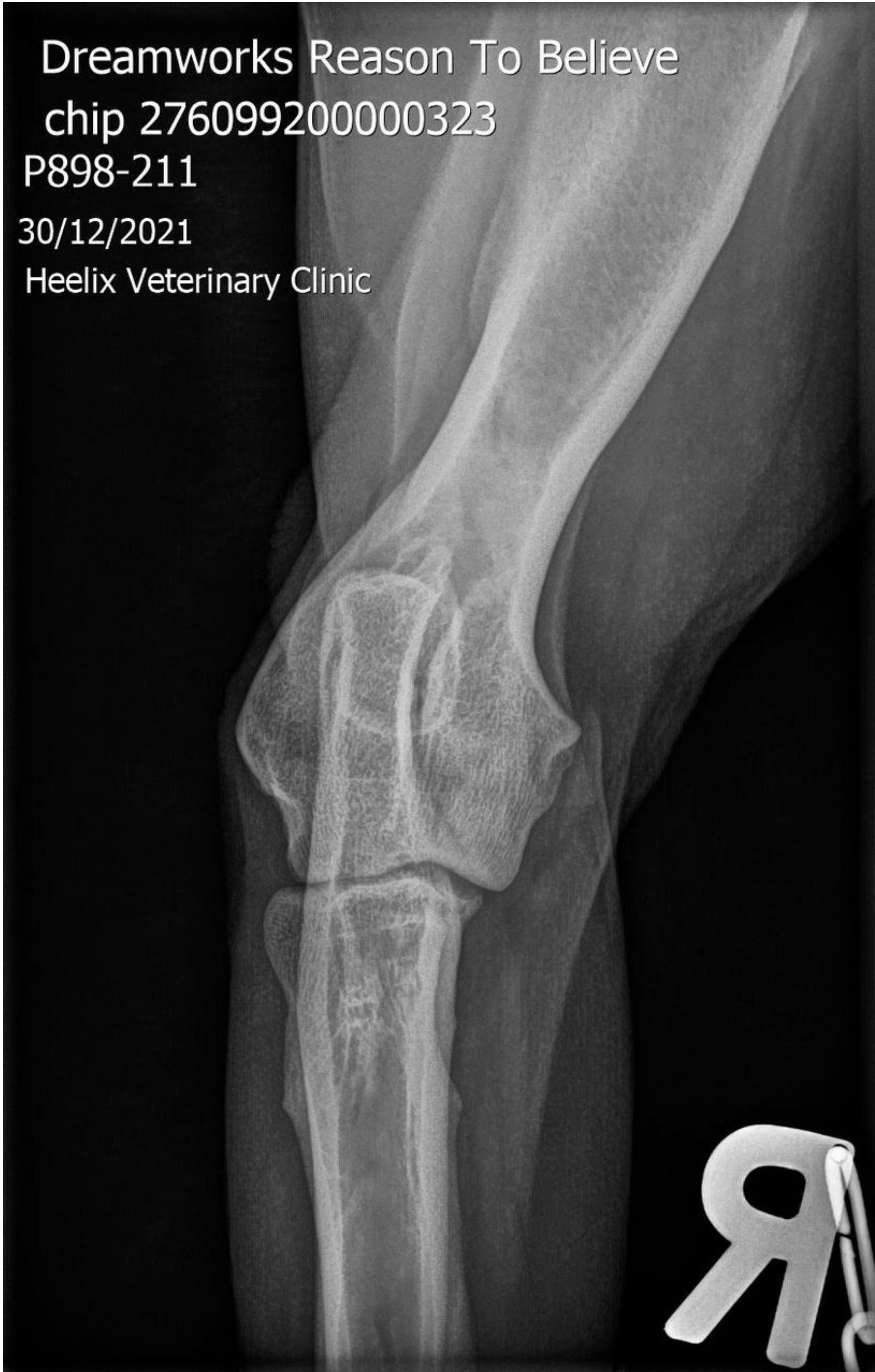

Dreamworks Reason To Believe
chip 276099200000323

P898-211

30/12/2021



Dreamworks Reason To Believe
chip 276099200000323 P898-211
30/12/2021



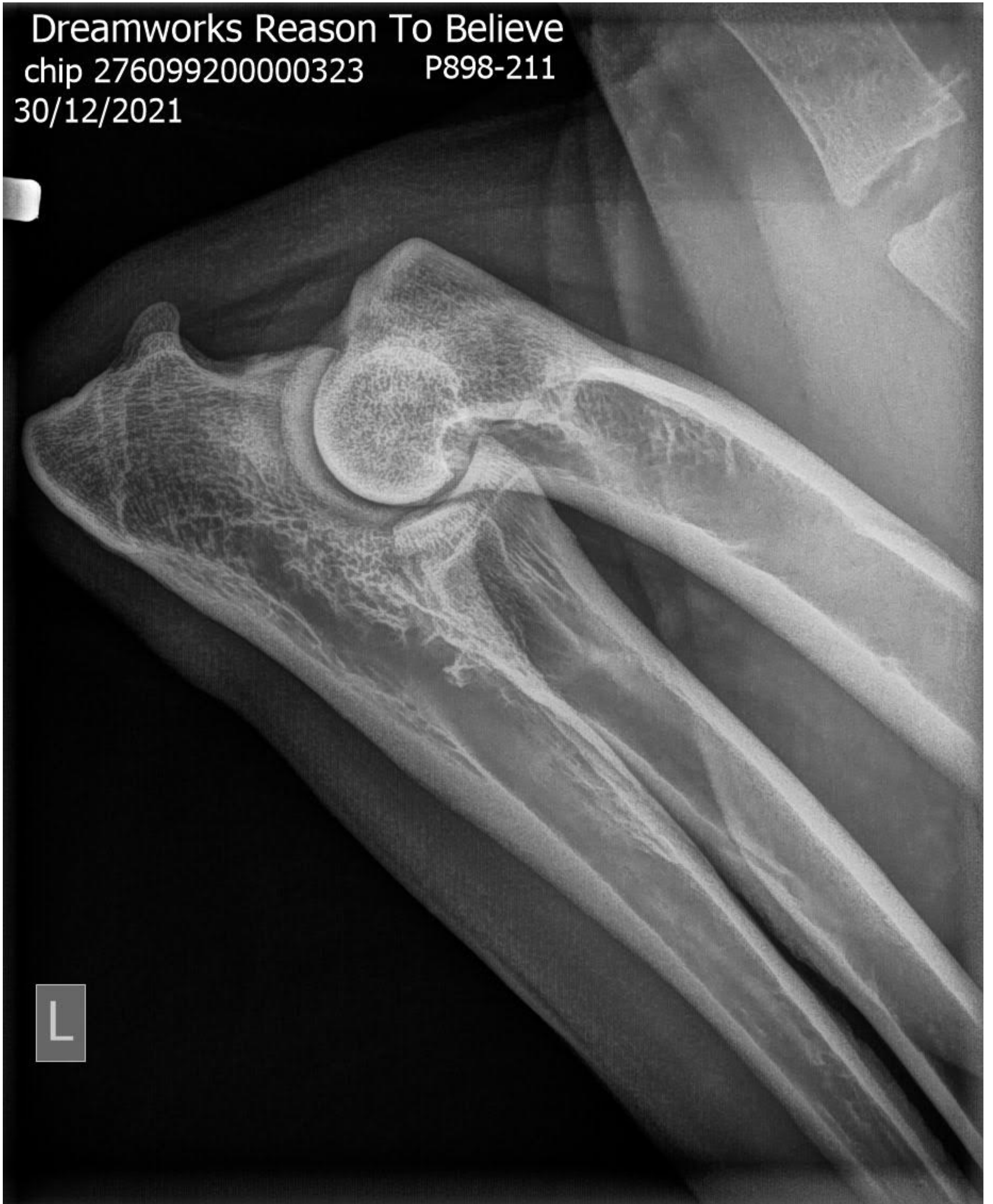

L

Dreamworks Reason To Believe
chip 276099200000323

P898-211

30/12/2021



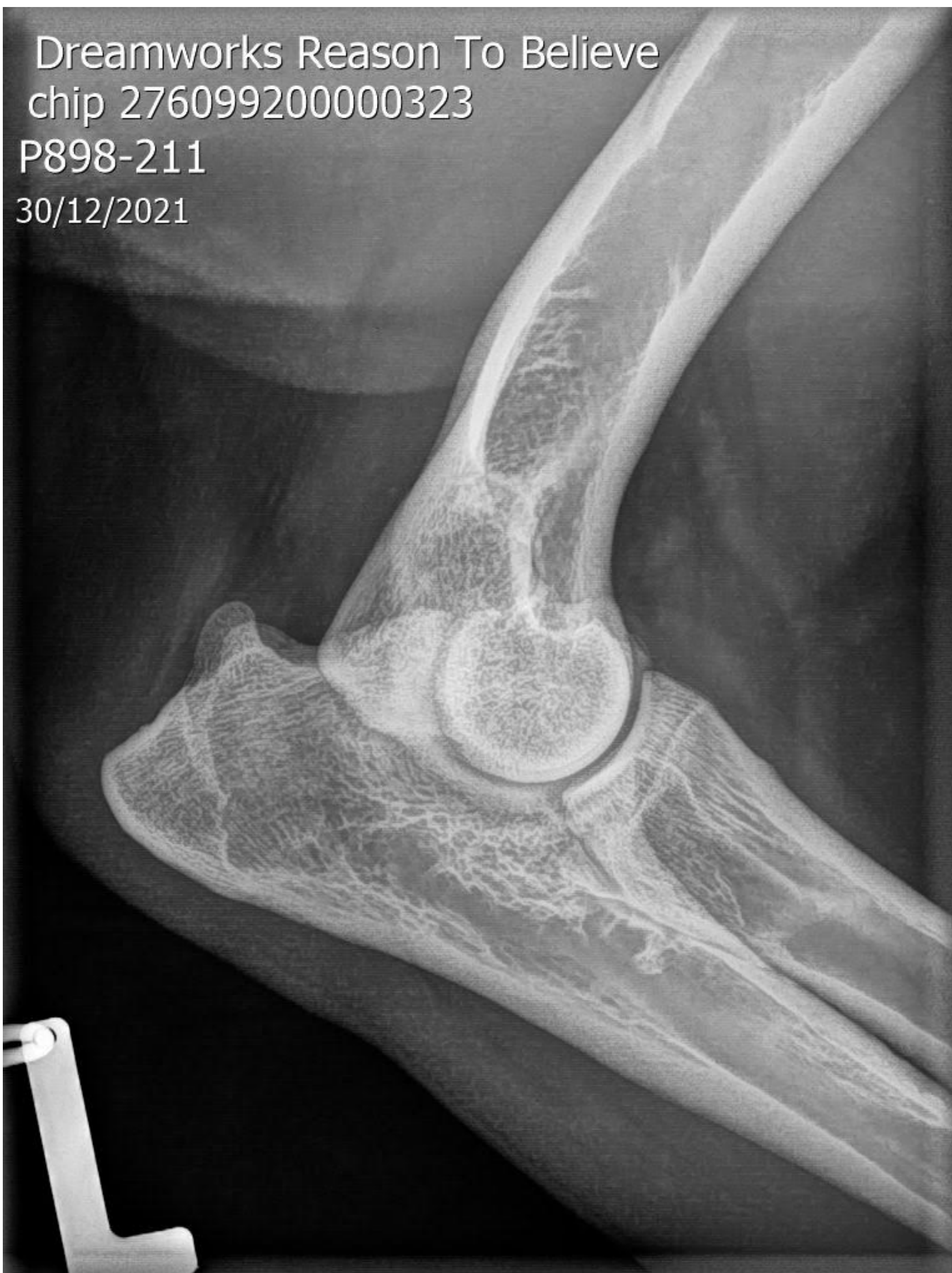

Dreamworks Reason To Believe

chip 276099200000323

P898-211

30/12/2021

Heelix Veterinary Clinic

R

